REVIEW

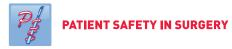

Open Access

Development of a surgical safety checklist for the performance of radical nephrectomy and tumor thrombectomy

Shivam Joshi¹, Michael A Gorin², Rajinikanth Ayyathurai^{3,4} and Gaetano Ciancio^{1,3,4,5*}

Abstract

Background: The surgical management of renal cell carcinoma with invasion of the renal vein or inferior vena cava is associated with significant rates of perioperative morbidity and mortality. In this report we propose a surgical checklist aimed at reducing adverse events associated with the resection of these tumors.

Methods: This review describes the development of an evidence- and experience-based surgical checklist aimed at improving the perioperative safety of patients undergoing radical nephrectomy and tumor thrombectomy.

Results: Reducing the risk of complications during the surgical management of renal tumors with venous invasion begins with appropriate pre-operative imaging aimed at defining the cranial extent of the tumor thrombus, thus facilitating accurate preoperative planning. Other key elements of the checklist are aimed at ensuring clear and precise pre-, intra- and postoperative communication between members of the multidisciplinary-care team.

Conclusion: A standardized surgical checklist may help to increase the perioperative safety of patients undergoing radical nephrectomy and tumor thrombectomy. Future validation studies are required to determine the clinical feasibility and post-implementation safety profile of this new checklist.

Keywords: Checklist, Renal cell carcinoma, Inferior vena cava, Tumor thrombus

Introduction

Renal cell carcinoma (RCC) is known to invade the renal vein or inferior vena cava (IVC) in 4 to 10% of cases [1]. The management of these tumors is limited to surgical intervention which is associated with significant rates of perioperative morbidity and mortality ranging from 11.5% to 25% and 1.5% to 6%, respectively [2-4]. The high rate of complications associated with radical nephrectomy and tumor thrombectomy has drawn attention to ways to improve the safety of this procedure.

Borrowing from lessons learned in the aviation industry, in 2008 the World Health Organization (WHO) unveiled a universal surgical safety checklist aimed at minimizing perioperative morbidity and mortality [5]. Only one year after its debut, the checklist was shown to be effective in significantly improving surgical safety [6].

* Correspondence: gciancio@med.miami.edu

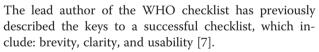

In the field of urology, surgical checklists have recently been described for the performance of transurethral resection of bladder tumor as well as partial nephrectomy [8,9]. Herein, we propose a checklist for performing radical nephrectomy for RCC with renal vein or IVC involvement. Our checklist is divided into three sections: (1) preoperative workup and surgical planning (2) the operating room, and (3) case closure/sign-out.

Methods

A safety checklist for the surgical management of RCC with tumor thrombus was developed based on a review of the English-language literature and our own operative experience (Table 1). More specifically, PubMed was searched for contemporary articles which describe various technical aspects of performing radical nephrectomy for tumors with venous invasion. Those articles relevant



© 2012 Joshi et al.; licensee BioMed Central Ltd. This is an Open Access article distributed under the terms of the Creative Commons Attribution License (http://creativecommons.org/licenses/by/2.0), which permits unrestricted use, distribution, and reproduction in any medium, provided the original work is properly cited.

¹Miami Transplant Institute, Miami, FL, USA

³Department of Urology, University of Miami Miller School of Medicine, Miami, FL, USA

Full list of author information is available at the end of the article

Table 1 Checklist for the Performance of Radical Nephrectomy and Tumor Thrombectomy

Preoperative Workup	and Surgical Planning	
History and physical exam performed	Yes	No
Exam findings suggestive of a lack of collateral venous flow	Yes	No
Medical consultations obtained and recommendations acted on	Yes	No
Preoperative labs reviewed and abnormalities addressed	Yes	No
MRI or CT scan within last 30 days	Yes	No
Level of thrombus	I II	III IV
Presence of bland thrombus on imaging	Yes	No
Complete IVC obstruction on imaging	Yes	No
Presence of venous collaterals on imaging	Yes	No
Ancillary surgical teams consulted	Yes	No
Need for an IVC filter to be placed preoperatively	Yes	No
Informed consent obtained	Yes	No
Anticoagulation therapy addressed	Yes	No
Day of Surgery/	Operating Room	
Ancillary teams reminded	Yes	No
ICU team notified	Yes	No
Medications and allergies re-reviewed	Yes	No
Previous anesthesia history reviewed	Yes	No
Airway and aspiration risk evaluated	Yes	No
Labs obtained day of surgery reviewed	Yes	No
Surgical Site Marked	Yes	No
Blood products available	Yes	No
Cell saver available	Yes	No
Display of appropriate imaging	Yes	No
Anticipated equipment sterilized and in the room	Yes	No
Introduction of all team members	Yes	No
Confirm patient identity, procedure and site	Yes	No
Delivery of antibiotic prophylaxis	Yes	No
Arterial, peripheral, and central line placement	Yes	No
TEE available	Yes	No
Need for VVP and/or CPBP assessed and available	Yes	No
Need for IVC resection assessed and graft material available	Yes	No
Case Closure	and Sign-out	
Instrument, sharp, and towel counts correct	Yes	No
Surgical specimens marked and identified	Yes	No
Brief operative note completed	Yes	No
Patient presented to ICU/recovery team notified	Yes	No

to patient safety were reviewed and common practices were incorporated into our checklist.

Checklist components

Preoperative workup and surgical planning

Patient selection Surgery is indicated in patients without evidence of metastatic disease who are otherwise fit for

surgery. In the absence of metastatic disease, those undergoing surgery have 5-year survival rates approaching 70% [10]. Additionally, surgery may be considered in patients with metastatic disease for palliative measures such as to reduce pain or vena caval syndrome. However, the median survival for this subset of patients is estimated at less than 2 years [11]. **Preoperative evaluation** A complete history and physical examination should be performed for all patients. Special attention should be paid to the patient's past medical history and performance status, as many patients will require referral to a cardiologist or internist for medical optimization prior to surgery. Further, the surgeon should document the presence or absence of lower extremity edema, which is an important factor in determining whether a patient can tolerate a surgical interruption of the IVC. The absence of lower extremity edema suggests the development of venous collaterals.

Other components of the preoperative workup include routine lab work (i.e. serum electrolytes, a complete blood count, liver function tests and a coagulation panel), chest x-ray and possibly a nutritional assessment. Working in collaboration with a medicine specialist, additional studies may be required to evaluate a patient's cardiac and respiratory status. This may include a stress test and/or an echocardiogram. In addition, cessation of preoperative anticoagulation and the need for bridging therapy should also be addressed.

Operative planning The most important information needed for operative planning is the level of tumor extension. Adverse event rates have been shown to increase with higher levels of the tumor thrombus [12]. Preoperative imaging can accurately identify the level and volume of the tumor thrombus, presence of a coexisting bland (i.e. blood) thrombus, presence of contralateral disease, and if caval wall invasion has occurred.

The presence of a coexisting bland thrombus increases the possibility that the patient will need to undergo an IVC resection, or less preferably placement of an IVC filter [13]. Magnetic resonance imaging (MRI) is currently the gold standard for detecting a tumor thrombus level with 100% sensitivity [14]. In patients with metallic implants (e.g. pacemakers, metal plates or screws), MRI is typically contraindicated and multidetector computerized tomography can be used instead [15]. Preoperative imaging should ideally be performed within 14 days of surgery and at the longest within 30 days of surgery [16].

Anesthesia and surgical consultations Prior to the day of surgery, the patient should be evaluated by the anesthesia team. This should include an assessment of the patient's airway, prior anesthesia history, and medical comorbidities. In addition, the surgeon should begin communication with other surgical specialists who may be required to aid in the procedure. Commonly this includes a vascular and/or cardiothoracic surgeon. For complex cases, it is often necessary to hold a multidisciplinary meeting several days in advance of the procedure. On the day of surgery, operative cases that may require the assistance of ancillary care teams should not start until the appropriate teams have been notified or reminded of their possible need. Patients postoperatively going to the intensive care unit should be presented to the ICU team the morning of surgery. Finally, any specific surgical items or equipment should be requested at this point to allow sufficient time for them to be acquired prior to the beginning of the surgery.

Operating room

Since serious complications can arise even with the management of level I tumor thrombi, all patients should have an arterial, peripheral, and central line placed and also have blood products readily available. For level I and level II tumor thrombi, our group has had a median estimated blood loss of 275 mL with 75% of patients requiring at least 1 transfused unit of blood [17]. However, the quantity of blood products needed on stand-by should increase with higher level tumor thrombi. For level III tumor thrombi, the mean blood loss was 500 mL (range 100 to 5,000) [18]. As would be expected, the management of supradiaphragmatic tumor thrombi are the most complex and have had a mean blood loss of 2960 mL (range 500 to 7000) requiring a mean 9 units of blood (range 0 to 16) [19]. Cell saving techniques should be considered in patients who are expected to have massive blood loss or are unable to receive homologous blood products.

Prior to incision, a "time out" should be performed in accordance with the recommendations of the WHO [5]. Important aspects of a "time out" include introduction of all team members; confirmation of the appropriate patient, site, and procedure; the display of appropriate imaging; the delivery of antibiotic prophylaxis, and that any anticipated critical, surgical events have been reviewed. It is important for the nursing staff to ensure that all necessary surgical instruments are readily available and have been appropriately sterilized. Some aspects of the checklist may seem repetitive or mundane; however, they serve an important purpose in minimizing preventable errors. An evaluation of the success of the WHO's checklist showed a decrease in overall death rate from 1.5% to 0.8% (P= 0.003) and inpatient complications from 11.0% to 7% (P< 0.001) in first 30 days after surgery [6].

Depending on the level of the tumor thrombus, the surgical management can be more or less complex. Our group has previously described the important steps involved in the surgical procedures for the management of different levels of tumor thrombi [17-21]. We briefly review several important aspects:

Venovenous bypass (VVBP)

VVBP can be used in the treatment of level III and IV tumor thrombi to avoid complications associated with decreased venous return to the heart. However, VVBP introduces its own set of risks including the possibility for lymphocele, infection, vessel injury due to vascular access, and air embolism [22,23]. VVBP also may not be needed given that a large, chronic thrombus would have fostered the development of collaterals through the lumbar, azygous, and hemiazygous veins [24].

Cardiopulmonary bypass (CPBP) with or without deep hypothermic circulatory arrest (DHCA)

For tumor thrombi extending above the diaphragm, the traditional approach has been the use of a sternotomy and CPBP with DHCA [25,26]. CPBP has also been used for patients undergoing removal of major tumor emboli from the pulmonary artery. However, CPBP is associated with several complications including coagulopathy, central nervous system dysfunction, increased risk of increased blood loss and transfusion requirements, perioperative renal dysfunction, and multi-organ failure [25,26]. CPBP should be reserved only for large intraatrial tumor thrombi or major tumor emboli. CPBP can be avoided in patients with smaller atrial thrombi or those terminating at the cavo-atrial junction using an entirely transabdominal approach [18]. A transabdominal approach can be used to safely remove tumors with IVC involvement [18-21].

Intraoperative transesophageal echocardiography (TEE)

Intraoperative TEE is indicated for all tumors which extend to at least the level of the major hepatic veins. In these cases, TEE is essential as it provides real-time information regarding the proximal extent of the tumor which may change with manipulation of the IVC or arterial clamping.

IVC resection

Resection of the vena caval wall should be avoided when the tumor is free floating and therefore can be easily extirpated following a simple cavotomy. However, it may be necessary to resect the IVC in cases of adherent or invasive tumors so as to ensure complete local resection. Of note, one report showed no 5-year survivors in the setting of incomplete local resection [27]. In a recent report from our group, we observed that the presence of a bland thrombus increases the likelihood that IVC wall invasion is present requiring IVC resection [13]. In the setting of a large, long-standing thrombus, collaterals may be present and likely preclude the need for IVC replacement. Clinically, complete venous obstruction without the presence of collaterals presents as lower extremity edema and dilated abdominal wall veins. Radiographically, collaterals can be seen as dilated azygous, hemiazygous, or lumbar veins [24]. Cases lacking collateral circulation which require complete IVC resection typically necessitate the use of a synthetic interpositional graft.

Presence of bland thrombus

Concomitant bland thombus is present in 15-20% of cases with level II-IV tumors [13]. While some groups advocate for the preoperative placement of an IVC filter to prevent an embolic event, we disagree with this practice as it risks incorporation of the filter into the thrombus.

Case closure and signout

Prior to closure of the surgical incision, the surgical team should ensure that the instrument, sharp, and towel counts are correct. Any surgical specimens being sent for pathological analysis should be appropriately marked and identified. A brief operative note should be completed prior to patient transport to ensure accurate communication to teams in the post-operative recovery area or ICU. At the time of patient handoff, the surgeon should speak directly with the receiving team to ensure continuity of care.

Conclusion

Radical nephrectomy for RCC with venous invasion is associated with high rates of perioperative morbidity and mortality. The proposed surgical checklist aims to improve the perioperative safety for patients undergoing this procedure. Future validation studies are required to determine the clinical feasibility and post-implementation safety profile of the proposed checklist.

Abbreviations

CPBP: Cardiopulmonary bypass; DHCA: Deep hypothermic circulatory arrest; ICU: Intensive care unit; IVC: Inferior vena cava; MRI: Magnetic resonance imaging; RCC: Renal cell carcinoma; TEE: Transesophageal echocardiography; WBP: Venovenous bypass; WHO: World health organization.

Competing interests

The authors declare that they have no competing interests.

Authors' contributions

GC and RA conceived the manuscript. SJ and MAG drafted the manuscript. All authors participated in the critical revision of the manuscript. All authors read and approved the final manuscript.

Author details

¹Miami Transplant Institute, Miami, FL, USA. ²James Buchanan Brady Urological Institute, Johns Hopkins Medical Institutions, Baltimore, MD, USA. ³Department of Urology, University of Miami Miller School of Medicine, Miami, FL, USA. ⁴Jackson Memorial Hospital, Miami, FL, USA. ⁵Department of Surgery, Division of Transplantation, University of Miami Miller School of Medicine, Post Office Box 012440, Miami, FL 33101, USA.

Received: 22 October 2012 Accepted: 12 December 2012 Published: 15 December 2012

References

- Kim HL, Zisman A, Han KR, Figlin RA, Belldegrun AS: Prognostic significance of venous thrombus in renal cell carcinoma. Are renal vein and inferior vena cava involvement different? J Urol 2004, 171:588–591.
- Sweeney P, Wood CG, Pisters LL, Slaton JW, Vaporciyan A, Munsell M, Carpenter S, Putnam J, Swisher SG, Walsh G, Swanson D, Dinney CP: Surgical management of renal cell carcinoma associated with complex inferior vena caval thrombi. Urol Oncol 2003, 21:327–333.
- Kaag MG, Toyen C, Russo P, Cronin A, Thompson RH, Schiff J, Bernstein M, Bains M: Radical nephrectomy with vena caval thrombectomy: a contemporary experience. *BJU Int* 2011, 107:1386–1393.
- Blute ML, Leibovich BC, Lohse CM, Cheville JC, Zincke H: The Mayo Clinic experience with surgical management, complications and outcome for patients with renal cell carcinoma and venous tumour thrombus. *BJU Int* 2004, 94:33–41.
- World Alliance for Patient Safety: WHO guidelines for safe surgery 2008; 2012. URL: http://www.who.int/patientsafety/safesurgery/knowledge_base/ SSSL_Brochure_finalJun08.pdf.
- Haynes AB, Weiser TG, Berry WR, Lipsitz SR, Breizat AH, Dellinger EP, Herbosa T, Joseph S, Kibatala PL, Lapitan MC, Merry AF, Moorthy K, Reznick RK, Taylor B, Gawande AA, Safe Surgery Saves Lives Study Group: A surgical safety checklist to reduce morbidity and mortality in a global population. N Engl J Med 2009, 360:491–499.
- 7. Gawande AA: The Checklist Manifesto. New York: Metropolitan Books; 2009.
- Pan D, Soloway MS: The importance of transurethral resection in managing patients with urothelial cancer in the bladder: proposal for a transurethral resection of bladder tumor checklist. *Eur Urol* 2012, 61:1199–1203.
- Nepple KG, Sandhu GS, Rogers CG, Allaf ME, Kaouk JH, Figenshau RS, Stifelman MD, Bhayani SB: Description of a multicenter safety checklist for intraoperative hemorrhage control while clamped during robotic partial nephrectomy. Patient Saf Surg 2012, 6:8.
- Martinez-Salamanca JI, Huang WC, Millan I, Bertini R, Bianco FJ, Carballido JA, Ciancio G, Hernandez C, Herranz F, Haferkamp A, Hohenfellner M, Hu B, Koppie T, Martinez-Ballesteros C, Montorsi F, Palou J, Pontes JE, Russo P, Terrone C, Villavicencio H, Volpe A, Libertino JA, International Renal Cell Carcinoma-Venous Thrombus Consortium: Prognostic impact of the 2009 UICC/AJCC TNM staging system for renal cell carcinoma with venous extension. *Eur Urol* 2011, 59:120–127.
- Slaton JW, Balbay MD, Levy DA, Pisters LL, Nesbitt JC, Swanson DA, Dinney CP: Nephrectomy and vena caval thrombectomy in patients with metastatic renal cell carcinoma. *Urology* 1997, 50:673–677.
- Karnes RJ, Blute ML: Surgery insight: management of renal cell carcinoma with associated inferior vena cava thrombus. *Nat Clin Pract Urol* 2008, 5:329–339.
- Ayyathurai R, Garcia-Roig M, Gorin MA, Gonzalez J, Manoharan M, Kava BR, Soloway MS, Ciancio G: Bland thrombus association with tumour thrombus in renal cell carcinoma: analysis of surgical significance and role of inferior vena caval interruption. *BJU Int* 2012, doi:10.1111/j.1464-410X.2012.11128.x. Epub ahead of print.
- Oto A, Herts BR, Remer EM, Novick AC: Inferior vena cava tumor thrombus in renal cell carcinoma: staging by MR imaging and impact on surgical treatment. AJR Am J Roentgenol 1998, 171:1619–1624.
- Hallscheidt PJ, Fink C, Haferkamp A, Bock M, Luburic A, Zuna I, Noeldge G, Kauffmann G: Preoperative staging of renal cell carcinoma with inferior vena cava thrombus using multidetector CT and MRI: prospective study with histopathological correlation. J Comput Assist Tomogr 2005, 29:64–68.
- Woodruff DY, Van Veldhuizen P, Muehlebach G, Johnson P, Williamson T, Holzbeierlein JM: The perioperative management of an inferior vena caval tumor thrombus in patients with renal cell carcinoma. Urol Oncol 2011, Epub ahead of print.
- Gorin MA, Garcia-Roig M, Shirodkar SP, Gonzalez J, Ciancio G: Modified surgical technique for the management of renal cell carcinoma with level I or II tumor thrombus. *Urology* 2012, **79**:478–481.
- Ciancio G, Vaidya A, Savoie M, Soloway M: Management of renal cell carcinoma with level III thrombus in the inferior vena cava. J Urol 2002, 168:1374–1377.
- Ciancio G, Shirodkar SP, Soloway MS, Livingstone AS, Barron M, Salerno TA: Renal carcinoma with supradiaphragmatic tumor thrombus: avoiding sternotomy and cardiopulmonary bypass. *Ann Thorac Surg* 2010, 89:505–510.

- Ciancio G, Soloway M: Resection of the abdominal inferior vena cava for complicated renal cell carcinoma with tumour thrombus. *BJU Int* 2005, 96:815–818.
- 21. Gonzalez J, Angulo J, Ciancio G: Surgical management of renal cell cancer with tumor thrombus through an exclusive transabdominal approach. *Arch Esp Urol* 2011, **64**:297–309.
- Khoury GF, Mann ME, Porot MJ, Abdul-Rasool IH, Busuttil RW: Air embolism associated with veno-venous bypass during orthotopic liver transplantation. *Anesthesiology* 1987, 67:848–851.
- Chari RS, Gan TJ, Robertson KM, Bass K, Camargo CA Jr, Greig PD, Clavien PA: Venovenous bypass in adult orthotopic liver transplantation: routine or selective use? J Am Coll Surg 1998, 186:683–690.
- Clayman RV Jr, Gonzalez R, Fraley EE: Renal cancer invading the inferior vena cava: clinical review and anatomical approach. J Urol 1980, 123:157–163.
- Stewart JR, Carey JA, McDougal WS, Merrill WH, Koch MO, Bender HW Jr: Cavoatrial tumor thrombectomy using cardiopulmonary bypass without circulatory arrest. Ann Thorac Surg 1991, 51:717–721. discussion 721-2.
- Novick AC, Kaye MC, Cosgrove DM, Angermeier K, Pontes JE, Montie JE, Streem SB, Klein E, Stewart R, Goormastic M: Experience with cardiopulmonary bypass and deep hypothermic circulatory arrest in the management of retroperitoneal tumors with large vena caval thrombi. *Ann Surg* 1990, 212:472–476. discussion 476-7.
- Nesbitt JC, Soltero ER, Dinney CP, Walsh GL, Schrump DS, Swanson DA, Pisters LL, Willis KD, Putnam JB Jr: Surgical management of renal cell carcinoma with inferior vena cava tumor thrombus. *Ann Thorac Surg* 1997, 63:1592–1600.

doi:10.1186/1754-9493-6-27

Cite this article as: Joshi *et al.*: Development of a surgical safety checklist for the performance of radical nephrectomy and tumor thrombectomy. *Patient Safety in Surgery* 2012 **6**:27.

Submit your next manuscript to BioMed Central and take full advantage of:

- Convenient online submission
- Thorough peer review
- No space constraints or color figure charges
- Immediate publication on acceptance
- Inclusion in PubMed, CAS, Scopus and Google Scholar
- Research which is freely available for redistribution

) BioMed Central

Submit your manuscript at www.biomedcentral.com/submit